

Renal cancer in recipients of kidney transplant

Prajwal Dhakal,¹ Smith Giri,² Krishmita Siwakoti,³ Supratik Rayamajhi,¹ Vijaya Raj Bhatt⁴

¹Michigan State University, East Lansing, MI; ²The Yale New Haven Hospital, New Haven, CT; ³University of Tennessee, Memphis, TN; ⁴University of Nebraska Medical Center, Omaha, NE, USA

Abstract

The aim of our study is to determine characteristics and outcomes of kidney cancer in renal transplant recipients. MEDLINE® database was searched in June 2015 to identify cases of kidney cancer in renal transplant recipients. We include also a new case. Descriptive statistics were used for analysis. Forty-eight (48) recipients reported in 25 papers met the eligibility criteria. The median age was 47 years (range 9-66); 27% were females. Chronic glomerulonephritis, cystic kidney disease and hypertension were common indications for renal transplant. Among donors 24% were females and the median age was 52.5 years (17- 73); 62% of kidney cancers were donor-derived. The median interval between transplant and cancer diagnosis was shorter for cancer of recipient versus donor origin (150 vs. 210 days). Clear cell carcinoma was diagnosed in 17%. 25% had metastasis at diagnosis. Kidney explantation or excision was done in 90% and 84% of cases with and without metastasis respectively. The median survival was 72 months. Actuarial 1-year and 5-year survival rates were 73.4% and 55.1% respectively. Among the recipients from 7 donors who subsequently developed malignancy, 57% were dead within a year. Kidney transplant recipients have a small risk of kidney cancer, which affects younger patients and occurs within a year of transplant, likely due to immunosuppression. Whether the use of older donors may increase the likelihood needs further investigation. The presence of metastasis, explantation or excision of affected kidney and development of cancer in donors predict outcomes. The results may guide patient education and informed decision-making.

Introduction

Transmission of malignancy from organ

donor to recipient, well-recognized complication of transplantation,¹ is rare but frequently unavoidable.² About 17,000 of kidney transplants are performed in the US yearly and malignancy is the second most common cause of death (after cardiovascular events and infection) in these cases.³ In patients with transplants, the incidence of kidney cancer is estimated to be approximately 5%; 10% of these kidney cancers arise in renal grafts.^{4,5} The rarity of kidney cancers in kidney transplant recipients precludes understanding of the demographics, characteristics, treatment methods and outcomes of this entity. Most of these cancers are treated with explantation or excision of the graft. Chemotherapy and radiotherapy are used mostly as an adjunct. Here we present a case which was treated with explantation, followed by radiation therapy for recurrent disease. We have also reviewed cases of renal malignancy in renal transplant recipients.

Materials and Methods

A systematic search of MEDLINE database (via PubMed) was conducted in July 2015 to identify articles describing a new diagnosis of kidney cancer following kidney transplant. The following terms were utilized for selecting the articles: (Kidney Transplantation OR Renal Transplantation OR Organ Transplantation) AND (malignant OR cancer OR tumor) AND (transmission). The bibliography of each article was hand-searched for additional reports. Only reports published in English language were included. Of a total of 420 searches, 24 articles met the eligibility criteria (Figure 1). Additionally, we also describe an original case report.

During analysis, details of the patient, transplant history, diagnosis of kidney cancer, therapy, complications and outcomes were obtained until the last follow-up of the patient.

Results

A 55-year-old male presented to emergency department complaining of abdominal pain, distention, as well as nausea and vomiting of 2 days' duration. He had a bilateral kidney transplant one year ago for end stage renal disease secondary to chronic hypertension. His post-transplant course was complicated by ureteral strictures, enterocutaneous fistula and recurrent small bowel obstructions. The patient was on mycophenolate mofetil, prednisone and

Correspondence: Prajwal Dhakal, Michigan State University, Department of Internal Medicine, 788 Service Road, B301 Clinical Center, East Lansing, MI, 48824, USA. Tel.: +1.517.353.5100 - Fax: +1.517.432.2759. E-mail: prazwal@gmail.com

Key words: Kidney cancer; transplant; kidney transplant; recipients.

Acknowledgement: Vijaya Bhatt is supported by the 2015-2016 Physician-Scientist Training Program Grant from the College of Medicine, University of Nebraska Medical Center.

Contributions: VRB, concept; PD, SG, VRB, literature search; PD, SG, KS, SR, VRB, data analysis, manuscript writing and final approval.

Conflict of interest: the authors declare no potential conflict of interest.

Conference presentation: this paper was presented as a poster in American College of Physicians-Michigan Chapter Abstract Competition 2015-16.

Received for publication: 20 April 2016.

Revision received: 29 December 2016.

Accepted for publication: 14 February 2017.

This work is licensed under a Creative Commons Attribution NonCommercial 4.0 License (CC BY-NC 4.0).

©Copyright P. Dhakal et al., 2017
Licensee PAGEPress, Italy
Rare Tumors 2017; 9:6550
doi:10.4081/rt.2017.6550

tacrolimus to avoid graft rejection. He had a history of heavy smoking, alcohol consumption and cocaine use, but had quit one year ago. Physical examination revealed heart rate of 109 beats/min, blood pressure of 134/96 mm Hg, respiratory rate of 20/min and temperature of 36.6°C. On abdominal examination, there was diffuse tenderness and high-pitched bowel sounds. Rest of the examination was normal.

Laboratory studies included white blood cell count of 10,200/μL with 78% granulocytes, hemoglobin of 16.6 g/dL and platelet count of 155,000/μL. He had a creatinine of 1.04 mg/dL, blood urea nitrogen of 13 mg/dL, sodium of 138 mmol/L, potassium of 3.3 mmol/L, and chloride of 100 mmol/L. Ultrasonography (USG) of right kidney demonstrated a transplanted kidney with a heterogeneous hyperechoic mass measuring 5.5×4.9×5.6 cm. Computed tomography (CT) scan of abdomen revealed right lower quadrant transplanted kidney with a new complex enhancing mass

involving the lower pole measuring 5.4×7.3×6.5 cm, which was highly concerning for malignancy. CT scan also demonstrated new gastric distention, dilated loops of small bowel, fecal material in distal small bowel loops, and air and stool throughout colon, which was concerning for small bowel obstruction. Whole body positron emission tomography (PET) scan depicted a 7.3×6.4×6.2 cm inferior pole mass within right lower quadrant kidney transplant with a maximum SUV of 9.6, suspicious for primary renal cell carcinoma versus lymphoma. Biopsy of the mass showed sarcomatoid carcinoma with squamous differentiation, possibly of the uroepithelial origin.

The patient underwent nephrectomy of the right transplanted kidney. Pathology revealed high-grade carcinoma with squamous differentiation and sarcomatoid areas (sarcomatoid carcinoma/carcinosarcoma) with a tumor size of 6.7 cm in the greatest dimension. Tumor appeared to be arising in the setting of keratinizing squamous metaplasia involving the right renal pelvis and calyceal system with invasion into renal parenchyma and peripelvic adipose tissue (pT3). Margins were positive in areas where capsule was stripped but there was no lymphovascular invasion. Periureteral tissue was also involved with invasive carcinoma with squamous differentiation. Cytogenetics report showed: 68-77,XXY,+1, add(1)(p11),i(1)(p10)x2,-3,+6,add(7)(p15),add(7)(p21),add(7)(q32),add(8)(p22),-9, i(9)(q10)x2,add(11)(q14),-13,-13,add(16)(q24), add(17)(p13),+add(19)(q13.3),+21,add(21)(p11.1)x2,-22,+7-12mar,0-3dmin[cp17]/129,s1x2[1]/46,XX[2].

A repeat PET/CT scan in a month revealed 2.1×5.5 cm soft tissue fullness in the right pelvis at the site of prior mass resection/nephrectomy. This lesion was markedly hypermetabolic with maximum standardized uptake value (SUV) of 13.0 compatible with recurrent local malignancy. Retroperitoneal and inguinal lymph nodes were not enlarged or PET-avid. The patient refused chemotherapy and therefore, was treated with a course of radiotherapy to 4230 cGy in 16 fractions. A follow-up PET scan showed a 1.9×1.7 cm minimally hypermetabolic focus of activity in the right pelvis with a SUV of 3.6. At 18 months' follow-up, the patient is alive without any recurrence of cancer.

Review of reported cases

A total of 48 patients reported in 25 articles (along with our case report) met the eligibility criteria (Table 1). The median age of

recipients was 47 years (range 9-66), and 27% were females. The cause for renal transplant were: chronic glomerulonephritis (22%, n=6),⁶⁻¹⁰ polycystic kidney disease (11%, n=3),^{8,11,12} hypertension (11%, n=3),^{13,14} IgA nephropathy (8%, n=2),¹⁰ renal pelvis carcinoma with left nephrectomy (4%, n=1),¹⁵ nephronophthisis (4%, n=1),¹⁶ congenital nephrotic syndrome (4%, n=1),¹⁰ amyloid disease (4%, n=1),¹⁷ diabetes mellitus (4%, n=1),⁶ interstitial nephritis (4%, n=1),¹⁸ Henoch-Schonlen purpura (4%, n=1),¹⁹ Alport syndrome (4%, n=1),¹⁸ neurogenic bladder (4%, n=1), obstructive uropathy (4%, n=1) and ESRD of unknown origin (8%, n=2).^{20,21}

The median age of donors was 52.5

years (range 17-73) with 24% of them being females. Where data was available, 60% (n=22) of the donors were cadaver,^{6-8,12-15,17,18,21-28} while the rest (n=15, 40%) were living.^{2,11,16,19,20,28,29} Six of the living donors were related to the recipients.^{16,19,20,28,29}

Seven donors were subsequently found to have malignancy including clear cell carcinoma,²⁰ hypernephroma,¹¹ anaplastic tumor on nephrostomy scar,²⁹ metastatic adenocarcinoma with unknown primary,¹³ primary hepatocellular carcinoma,⁹ metastatic giant and spindle cell carcinoma of thyroid,¹⁵ and a lung tumor.³⁰ Out of seven, 2 donors were diagnosed with malignancy after 8 months and 10 months of transplantation.^{28,29} One donor had a renal

Table 1. Kidney cancer in recipients of kidney transplant.

Variables	Non-metastatic kidney cancer	Metastatic kidney cancer
Age in years, median (range)	47 (12- 64)	48 (27- 66)
Female	40%	29%
Donor type	Living 55%; Cadaver 45%	Living 0%; Cadaver 100%
Donor age in years	54 (22-73)	52 (17-68)
Concomitant cancer in the donor	13%	20%
Latency period since kidney transplant (days)	Median 120 (0-6780)	Median- 210 (90-2190)
Histology (%RCC)	66	80
Explantation or excision	90%	84%

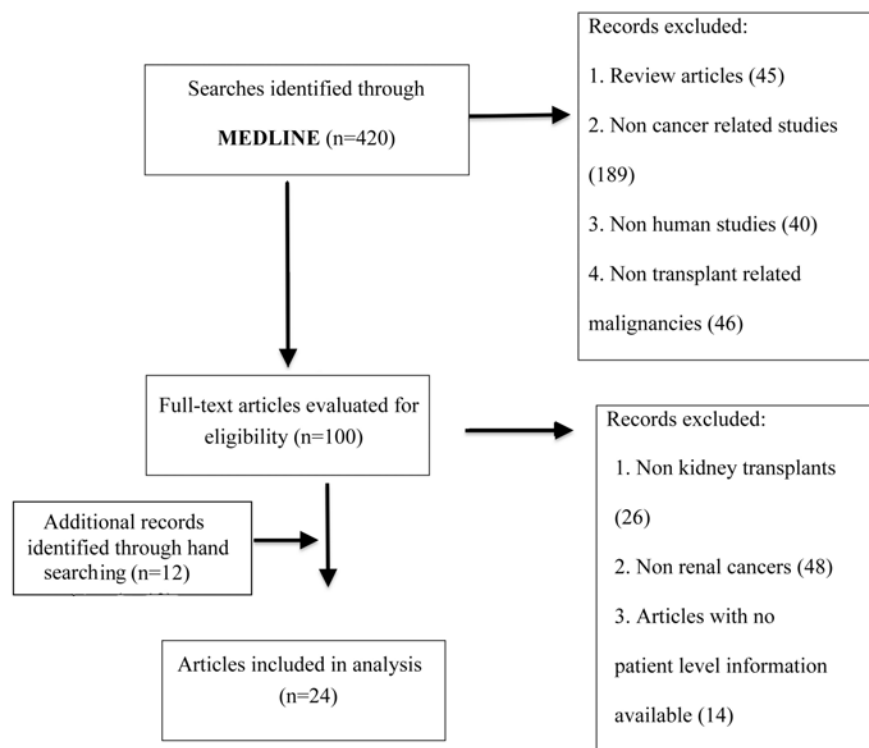

Figure 1. Flow diagram for selection of the articles.

cyst which was excised during the transplantation, and subsequently found to be a renal cell carcinoma.²⁰ Three donors had history of malignancy in other organs with no identified metastasis to kidney at the time of donation.^{9,13,15} Tunner *et al.* described a case in which a kidney with resected renal cell carcinoma was transplanted to a man in desperate need of functioning kidney.¹¹

The median time interval from transplantation to presentation or diagnosis of the malignancy in recipients was 210 days. The latency period between transplant and cancer diagnosis was 272 days in cancer of recipient origin in comparison to 210 days in those with cancer of donor origin.

Biopsy was done for the diagnosis of cancer in 100% (n=48) of recipients, and 69% (n=33) of the cancers had RCC. The most common type of RCC was clear cell carcinoma (27%, n=9)^{7,10,12-14,20,21,31} while the other types were: sarcomatoid (15%, n=5),^{2,8} angiosarcoma (6%, n=2),¹⁸ renal papillary tumor (6%, n=2),^{28,31} anaplastic (6%, n=2),^{25,29} chromophobe (3%, n=1),¹⁶ cystic adenocarcinoma (3%, n=1),³¹ anaplastic adenocarcinoma (3%, n=1),²⁹ giant and spindle cell carcinoma (3%, n=1),¹⁵ and undifferentiated (6%, n=2).^{17,22} The type of renal cell carcinoma was not mentioned in the rest (22%, n=7),^{2,6,19,31} Other tumors (31%, n=15) comprised 31% of the cases which included: undifferentiated cancer (20%, n=3),⁶ invasive urothelial carcinoma (7%, n=1)²⁴ papillary transitional cell carcinoma of bladder (7%, n=1).³¹ Thirty-three percent of the tumors were subsequently found to be benign and the type of cancer was not mentioned in the rest (33%, n=5).

Fifty-five percent (n=31) of the tumors were donor in origin, while 39% (n=22) originated from the recipient. The rest (6%, n=3) were determined to be derived from both donor and recipient. For example, one of the tumors in Pedotti *et al.*³¹ had 60% recipient and 40% donor DNA material indicative origin from both donor and recipient cell.

Explantation of the graft or excision of the tumor or a part of the graft, and discontinuation of immunosuppressants along with supportive treatment were used for management in most cases. Explantation or excision was done in 90% of the non-metastatic malignancies, while 84% of metastatic malignancies underwent explantation or excision. Chemotherapy,^{6,7,12,24,28} radiotherapy,^{13,18,29} or both¹⁸ were also used in 9 cases. While 64% (n=7) of the 9 cases had metastasis,^{7,12,13,17,18,24,32} 18% (n=2),²⁹ had no metastasis, and the status of metastasis was not mentioned in the rest, (18%,

n=2).⁶ In one case treated with local irradiation, distant metastasis was diagnosed at autopsy.²⁹ Local irradiation was administered to treat recurrent local malignancy in our case after initial explantation.

The median survival was estimated to be approximately 72 months. Actuarial 1-year and 5-year survival rates were 73.4% and 55.1% respectively. Out of eleven recipients, who died after transplant, 9 were due to malignancy-related causes,^{6,8,11,15,17,18,24,26,29} while 2 were due to other causes.² The recipient in Llamas *et al.*⁸ died 9 months post-transplant due to peritonitis secondary to sarcomatoid neoplasm of renal graft. Metastasis of the cancer was the cause of death in four recipients,^{15,17,18,29} while two recipients died due to intracerebral hemorrhage.^{6,24} Death due to invasion of renal cell carcinoma (RCC) aggressively into adjacent tissue accounted for the death in the patient reported by Tunner *et al.*¹¹ Among the recipients from 7 donors who subsequently developed malignancy, 57% (n=4),^{9,11,15,29} were dead within a year. The cause of death in all these recipients was malignancy-related.

Discussion

Our review revealed post renal transplant malignancy in a total of 48 recipients. RCC, the most common type of kidney cancer in adults, was diagnosed in the majority of our cases. Twenty-seven percent of the renal cell carcinoma were clear cell carcinoma which is the most common RCC type. RCC is also known to be the most frequently reported non-central nervous system (CNS) tumor transmitted by transplantation, followed by melanoma and choriocarcinoma.³³ Twelve percent of the cases in our review, including our case, had a sarcomatoid differentiation. The incidence of tumors with sarcomatoid differentiation in general population is estimated as 1-8%, although as high as 32% has been reported.³⁴⁻³⁷

In our review, the median age of recipients at diagnosis was 49 years while the median age of donors was 52.5 years. The median age at diagnosis for RCC is 64 in normal population, and is unusual in patients under 40 years of age and rare in children.³⁸⁻⁴⁰ Immunosuppression in recipients may be one of the factors behind the development of malignancy at an early age. In addition, RCC may also occur in children receiving renal allografts from adults.¹⁶

Chronic glomerulonephritis, hypertension and cystic diseases of kidney were the common factors leading to end stage renal disease in our review. Our case also had a

history of chronic hypertension and heavy smoking. In fact, hypertension, smoking, obesity and polycystic kidney disease have been well-recognized risk factors for the development of RCC in normal adults.⁴¹⁻⁴⁵

The malignancy in post-transplant cases might be due to *de novo* occurrence, recurrence of malignancy or donor-related malignancy. Compared to 3% in general population, RCC occurs *de novo* in 4.6% of cancers in organ allograft recipients.⁴⁶ Transmission of malignancy in an immunosuppressed recipient usually occurs when the tumor is undetected before the organ donation or it may be misdiagnosed as a benign condition such as cyst.²⁴ This incidence of tumor transmission may also have risen in recent years with the increased donor age.⁸ In our review, more than half of the tumors were donor in origin- including both donor-derived and donor-transmitted malignancies. Thirty-nine percent of the tumors in our review were recipient in origin. Nineteen out of the twenty cases were recipient in origin in Pedotti *et al.*,³¹ thus, suggesting that donor transmission of solid cancer was an unlikely event in their study. Microchimerism, a phenomenon of harboring small numbers of cells that originated in a genetically different individual, has been described in previous post-transplant cases. Three cases in our review demonstrated microchimerism.^{10,31} In a case review by Mengel *et al.*, two metanephric adenomas demonstrated microchimerism comprising both donor-and recipient-derived tumor cells, however, four other tumors were all of donor origin without chimerism.¹⁰ Thus, they concluded that tumors arising in renal transplants originate completely from graft cells except for metanephric adenomas. One of the cases in Pedotti *et al.*³¹ was also analyzed to be 60% recipient and 40% donor in origin. However, the cancer was considered to be a recipient origin because of greater percentage of recipient DNA.

Different factors such as type, level and extent of immunosuppression, the use of drugs such as cyclosporine and azathioprine, carcinogenic factors such as sun exposure, genetic predisposition to cancer, pretransplantation dialysis, and the presence of particular viral infections are associated with development of *de novo* neoplasia in transplant recipients.^{47,48} The overall level and extent of immunosuppression, as illustrated by more malignancies after cardiac transplant in comparison to renal transplant, appears to be the principal factor that increases the risk of post-transplant malignancy.⁴⁹ This is probably related to decreased immunosurveillance of neoplastic cells and depressed antiviral immune activity. A total of 7 donors in our review

had a history of or were diagnosed after transplant with malignancy. Previous studies have shown that about 45% of recipients of kidney transplant from donors with known or incidentally discovered malignancy develop the malignancy.²⁴ The risk of cancer transmission from donor to recipient is largely similar for all solid organ recipients.⁵⁰ The median time interval from transplantation to presentation or diagnosis of the malignancy in recipients was 270 days in our review. In a study published by Buell *et al.*, the mean time was approximately 2 months.⁵⁰ The short latency period may indicate a possibility of undetected cancer at the time of transplantation or rapidity of tumorigenesis in immunosuppressant transplant recipients. Almost two-thirds of the cases underwent explantation of the graft. Eleven percent underwent excision of the tumor of a part of the graft. In our case, explantation was done initially and then local irradiation was performed later to treat local recurrent malignancy. The patient refused chemotherapy but was doing well till last follow-up at 18 months. In one case treated with local irradiation, distant metastasis was diagnosed at autopsy.²⁹ Radiation therapy was used after explantation in 2 prior cases out of which one died,¹⁸ while the other remained in good clinical condition waiting for another kidney.¹³ Although guidelines are lacking, most cases with transplant related renal malignancy are treated primarily with explantation of the graft with chemotherapy and radiation therapy as adjunct in selected cases. Ribal *et al.*⁴⁶ have reported successful conservative surgery of renal tumors (nephron sparing) with preservation of graft function, but this is only recommended for single carcinoma less than 4 cm in size.

The outcome for transplant recipients with neoplastic complications is unclear. We calculated the median survival to be 72 months. Actuarial 1-year and 5-year survival rates were 73.4% and 55.1% respectively. In our review, 25% of deaths were related to malignancy. In a review of data from different sources by Briggs *et al.*,⁵¹ malignancy was thought to account for 9-16% of all deaths in renal transplant recipients. Various factors affect the prognosis of RCC in general. The survival difference is largely due to differences in stage in particular and grade, although cytogenetics also play a role.⁵²⁻⁵⁴ Cytogenetic abnormalities such as del(8p)-8, +12, and +20, p53, and gain of 5q31 have prognostic implications.^{52,55,56} The prognostic value of cytogenetic changes in RCC in transplant recipients has not been studied. The patient reported here had complex cytogenetic changes and was alive at 18-month follow-up.

Conclusions

Kidney transplant recipients have a small but definite risk of kidney cancer. It affects younger patients and usually occurs within a year of transplant, likely due to immunosuppression. Whether the use of older donors may increase the likelihood needs further investigation. Explantation or excision of the graft is the most important treatment for localized disease, while radiotherapy and chemotherapy may be used as adjunct in select cases. The presence of metastasis, explantation or excision of affected kidney and development of cancer in donors may predict outcomes. The results may guide patient education and informed decision-making.

References

- Murray J, Gleason R, Bartholomay A. Fourth report of the human kidney transplant registry: 16 September 1964 to 15 March 1965. *Transplantation* 1965;3:684.
- Desai R, Collett D, Watson CJ, et al. Cancer transmission from organ donors-unavoidable but low risk. *Transplantation* 2012;94:1200-7.
- Xu J, Murphy SL, Kochanek KD, Arias E. Mortality in the United States, 2015. NCHS data brief 2016:1-8.
- Penn I. Primary kidney tumors before and after renal transplantation. *Transplantation* 1995;59:480-5.
- Penn I. Occurrence of cancers in immunosuppressed organ transplant recipients. *Clin Transpl* 1998:147-58.
- Bental OH, Brekke IB, Lien B, et al. Rapid development of cancer in both kidney grafts after transplantation from a donor with undiagnosed malignant disease. *Transplantation Proc* 1994;26:1763.
- Kunisch-Hoppe M, Hoppe M, Bohle RM, et al. Metastatic RCC arising in a transplant kidney. *Eur Radiol* 1998;8:1441-3.
- Llamas F, Gallego E, Salinas A, et al. Sarcomatoid renal cell carcinoma in a renal transplant recipient. *Transplant Proc* 2009;41:4422-4.
- Zukoski CF, Killen DA, Ginn E, et al. Transplanted carcinoma in an immunosuppressed patient. *Transplantation* 1970;9:71-4.
- Mengel M, Jonigk D, Wilkens L, et al. Chimerism of metanephric adenoma but not of carcinoma in kidney transplants. *Am J Pathol* 2004;165:2079-85.
- Tunner WS, Goldsmith EI, Whitsell JC, 2nd. Human homotransplantation of normal and neoplastic tissue from the same organ. *J Urol* 1971;105:18-20.
- Yaich S, El'Aoud N, Zaghdane S, et al. Primary adenocarcinoma in a kidney allograft: a case report and review of the literature. *Transplant Proc* 2011;43:660-2.
- Homburg A, Kindler J, Hofstadter F, et al. Regression of an adenocarcinoma transmitted by a cadaver kidney graft. *Transplantation* 1988;46:777-9.
- McCarty TC, Jonsson J, Khawand N, et al. Transferral of a malignancy with a transplanted kidney. *Transplantation* 1989;48:877-9.
- Muiznieks HW, Berg JW, Lawrence W, Jr., Randall HT. Suitability of donor kidneys from patients with cancer. *Surgery* 1968;64:871-7.
- Greco AJ, Baluarte JH, Meyers KE, et al. Chromophobe renal cell carcinoma in a pediatric living-related kidney transplant recipient. *Am J Kidney Dis* 2005;45:e105-8.
- Beckingham IJ, O'Rourke JS, Bishop MC, et al. The use of DNA typing to clarify the origin of metastatic carcinoma after renal transplantation. A clinical and medico-legal problem. *Transpl Int* 1994;7:379-81.
- Thoning J, Liu Y, Bistrup C, et al. Transmission of angiosarcomas from a common multiorgan donor to four transplant recipients. *Am J Transplant* 2013;13:167-73.
- Lamb GW, Baxter GM, Rodger RS, Aitchison M. Partial nephrectomy used to treat renal cell carcinoma arising in a live donor transplant kidney. *Urol Res* 2004;32:89-92.
- Neipp M, Schwarz A, Pertschy S, et al. Accidental transplantation of a kidney with a cystic renal cell carcinoma following living donation: management and 1 yr follow-up. *Clin Transplant* 2006;20:147-50.
- Heinz-Peer G, Helbich T, Nottling B, et al. Renal cell carcinoma in an allograft kidney transplant. *Transplantation* 1994;57:475-8.
- Barrou B, Bitker MO, Delcourt A, et al. Fate of a renal tubulopapillary adenoma transmitted by an organ donor. *Transplantation* 2001;72:540-1.
- Detry O, De Roover A, de Leval L, et al. Transmission of an undiagnosed sarcoma to recipients of kidney and liver grafts procured in a non-heart beating donor. *Liver Transpl* 2005;11:696-9.
- Ferreira GF, de Oliveira RA, Jorge LB, et al. Urothelial carcinoma transmission via kidney transplantation. *Nephrol*

- Dial Transplant 2010;25:641-3.
25. Lotan D, Laufer J. Metastatic renal carcinoma in a pediatric recipient of an adult cadaveric donor kidney. *Am J Kidney Dis* 1995;26:960-2.
 26. Matter B, Zukoski CF, Killen DA, Ginn E. Transplanted carcinoma in an immunosuppressed patient. *Transplantation* 1970;9:71-4.
 27. Detroz B, Detry O, D'Silva M, et al. Organ transplantation with undetected donor neoplasm. *Transplant Proc* 1991;23:2657.
 28. Myron Kauffman H, McBride MA, Cherikh WS, et al. Transplant tumor registry: donor related malignancies. *Transplantation* 2002;74:358-62.
 29. Mocelin AJ. Letter: inadvertent transplant of a malignancy. *Transplantation* 1975;19:430.
 30. Kauffman HM. Malignancies in organ transplant recipients. *J Surg Oncol* 2006;94:431-3.
 31. Pedotti P, Poli F, Longhi E, et al. Epidemiologic study on the origin of cancer after kidney transplantation. *Transplantation* 2004;77:426-8.
 32. Myron Kauffman H, McBride MA, Cherikh WS, et al. Transplant tumor registry: donor related malignancies. *Transplantation* 2002;74:358-62.
 33. Penn I. Transmission of cancer from organ donors. *Ann Transplant* 1997;2:7-12.
 34. de Peralta-Venturina M, Moch H, Amin M, et al. Sarcomatoid differentiation in renal cell carcinoma: a study of 101 cases. *Am J Surg Pathol* 2001;25:275-84.
 35. Shuch B, Said J, La Rochelle JC, et al. Cyto-reductive nephrectomy for kidney cancer with sarcomatoid histology: is up-front resection indicated and, if not, is it avoidable? *J Urol* 2009;182:2164-71.
 36. Cheville JC, Lohse CM, Zincke H, et al. Sarcomatoid renal cell carcinoma: an examination of underlying histologic subtype and an analysis of associations with patient outcome. *Am J Surg Pathol* 2004;28:435-41.
 37. Tomera KM, Farrow GM, Lieber MM. Sarcomatoid renal carcinoma. *J Urol* 1983;130:657-9.
 38. Siemer S, Hack M, Lehmann J, et al. Outcome of renal tumors in young adults. *J Urol* 2006;175:1240-4.
 39. Thompson RH, Ordonez MA, Iasonos A, et al. Renal cell carcinoma in young and old patients: is there a difference? *J Urol* 2008;180:1262-6.
 40. Cook A, Lorenzo AJ, Salle JL, et al. Pediatric renal cell carcinoma: single institution 25-year case series and initial experience with partial nephrectomy. *J Urol* 2006;175:1456-60.
 41. Cumberbatch MG, Rota M, Catto JW, La Vecchia C. The role of tobacco smoke in bladder and kidney carcinogenesis: a comparison of exposures and meta-analysis of incidence and mortality risks. *Eur Urol* 2016;70:458-66.
 42. Adams KF, Leitzmann MF, Albanes D, et al. Body size and renal cell cancer incidence in a large US cohort study. *Am J Epidemiol* 2008;168:268-77.
 43. Ljungberg B, Campbell SC, Choi HY, et al. The epidemiology of renal cell carcinoma. *Eur Urol* 2011;60:615-21.
 44. Brennan JF, Stilmant MM, Babayan RK, Siroky MB. Acquired renal cystic disease: implications for the urologist. *Br J Urol* 1991;67:342-8.
 45. Wetmore JB, Calvet JP, Yu ASL, et al. Polycystic kidney disease and cancer after renal transplantation. *J Am Soc Nephrol* 2014;25:2335-41.
 46. Ribal MJ, Rodriguez F, Musquera M, et al. Nephron-sparing surgery for renal tumor: a choice of treatment in an allograft kidney. *Transplant Proc* 2006;38:1359-62.
 47. Miao Y, Everly JJ, Gross TG, et al. De novo cancers arising in organ transplant recipients are associated with adverse outcomes compared with the general population. *Transplantation* 2009;87:1347-59.
 48. Morath C, Mueller M, Goldschmidt H, et al. Malignancy in renal transplantation. *J of Am Soc Nephrol* 2004;15:1582-8.
 49. Buell JF, Gross TG, Woodle ES. Malignancy after transplantation. *Transplantation* 2005;80:S254-64.
 50. Buell JF, Beebe TM, Trofe J, et al. Donor transmitted malignancies. *Ann Transplant* 2004;9:53-6.
 51. Briggs JD. Causes of death after renal transplantation. *Nephrol Dialysis Transplant* 2001;16:1545-9.
 52. Gudbjartsson T, Hardarson S, Petursdottir V, et al. Histological subtyping and nuclear grading of renal cell carcinoma and their implications for survival: a retrospective nation-wide study of 629 patients. *Eur Urol* 2005;48:593-600.
 53. Tsui KH, Shvarts O, Smith RB, et al. Prognostic indicators for renal cell carcinoma: a multivariate analysis of 643 patients using the revised 1997 TNM staging criteria. *J Urol* 2000;163:1090-5.
 54. Elfving P, Mandahl N, Lundgren R, et al. Prognostic implications of cytogenetic findings in kidney cancer. *Br J Urol* 1997;80:698-706.
 55. Gunawan B, Huber W, Holtrup M, et al. Prognostic impacts of cytogenetic findings in clear cell renal cell carcinoma: gain of 5q31-qter predicts a distinct clinical phenotype with favorable prognosis. *Cancer Res* 2001;61:7731-8.
 56. Ljungberg B, Bozoky B, Kovacs G, et al. p53 expression in correlation to clinical outcome in patients with renal cell carcinoma. *Scand J Urol Nephrol* 2001;35:15-20.